

Submitted: 21/02/2017

Accepted: 17/06/2017

Published: 29/06/2017

Central vestibular syndrome in a red fox (*Vulpes vulpes*) with presumptive right caudal cerebral artery ischemic infarct and prevalent midbrain involvement

Mario Ricciardi^{1,*}, Floriana Gernone¹, Antonio De Simone² and Pasquale Giannuzzi¹

¹“Pingry” Veterinary Hospital, via Medaglie d’Oro 5, 70126 Bari, Italy

²“Chisimaio” Veterinary Clinic, via Chisimaio 32, 00199 Roma, Italy

Abstract

A wild young male red fox (*Vulpes vulpes*) was found in the mountainous hinterland of Rome (Italy) with a heavily depressed mental status and unresponsive to the surrounding environment. Neurological examination revealed depression, left circling, right head tilt, ventromedial positional strabismus and decreased postural reactions on the left side. Neurological abnormalities were suggestive of central vestibular syndrome. Two consecutive MRIs performed with 30 days interval were compatible with lacunar ischemic infarct in the territory of right caudal cerebral artery and its collateral branches. The lesion epicentre was in the right periaqueductal portion of the rostral mesencephalic tegmentum. Neuroanatomical and neurophysiological correlation between lesion localization and clinical presentation are discussed.

Keywords: Mesencephalon, Midbrain, MRI, Stroke, *Vulpes vulpes*.

Introduction

Cerebral ischemic stroke is a sudden interruption of arterial blood flow in a limited area of the brain caused by vascular obstruction, impaired vasodilation or increased blood viscosity leading to neuronal injury and parenchymal necrosis (Garosi *et al.*, 2006; Higgins *et al.*, 2006; Hillock *et al.*, 2006; Wessmann *et al.*, 2009; Giannuzzi *et al.*, 2014). Depending on the size of the involved vessel, cerebral infarcts are distinct in territorial infarcts, associated with disease of superficial, large diameter blood vessels and lacunar infarcts, deriving from disease of small, intraparenchymal, penetrating arteries (Garosi *et al.*, 2006). Clinical signs of focal ischemic encephalopathy are variable and ultimately related to the involved brain area (telencephalon; thalamus or midbrain; cerebellum; brainstem) (Hillock *et al.*, 2006). Although a large percentage, more or less 40%, of ischemic strokes have an unknown etiology, several underlying causes have been recognized in dogs and cats including, hypertension, endocrine, kidney, heart, metastatic diseases, parasitic thromboembolism (Garosi, 2010) and Evans’ syndrome (Giannuzzi *et al.*, 2014). Focal ischemic encephalopathy is frequently diagnosed in companion animals and, in the last decade, it has been more commonly recognized likely because of both increased awareness of it as a potential neurologic disorder and increased availability of magnetic resonance imaging (MRI) and computed tomography (Dewey, 2003; Hillock *et al.*, 2006). However, despite the large amount of medical data regarding ischemic

stroke in dogs, description of such condition in wild canids is lacking in veterinary literature.

In this paper, the authors describe the clinical signs, MRI findings and follow up of a presumptive focal ischemic encephalopathy in a wild red fox (*Vulpes vulpes*) in Southern Italy.

Case details

A wild young male red fox (*Vulpes vulpes*) weighting 10 kg was found in the mountainous hinterland of Rome (Italy) with a heavily depressed mental status and unresponsive to the surrounding environment. The animal was able to stand, with pronounced right head tilt, showing no aggressiveness nor fear towards humans. The fox received a single dose of dexamethasone and amoxicillin-clavulanic acid by the first examiner veterinarian and three days later the animal was referred to the Pingry Veterinary Hospital of Bari with an improved reactivity towards the surrounding environment. On physical examination, no abnormalities were observed. Neurological examination revealed depression, circling to the left, right sided head tilt and decreased postural reactions on the left side. Ventromedial positional strabismus was the most reliable abnormality detectable on cranial nerves examination (Fig. 1). The menace response was questionable on both eyes. Neurological abnormalities suggested a multifocal encephalic neuroanatomic localization with right forebrain and central vestibular system involvement. Because of the lack of a reliable clinical history, creating an appropriate differential diagnosis list was not possible.

*Corresponding Author: Dr. Mario Ricciardi. “Pingry” Veterinary Hospital, via Medaglie d’Oro 5, 70126 Bari, Italy.
Email: ricciardi.mario@alice.it

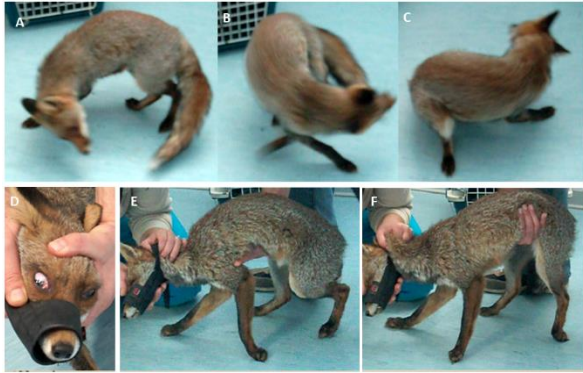

Fig. 1. Neurological examination. (A,B,C): Major neurological examination included depression, left circling with right head tilt. (D): Ventromedial positional strabismus on the right eye. (E,F): decreased postural reactions on the left side. Neurological abnormalities suggested a multifocal encephalic neuroanatomic localization with right forebrain and central vestibular system involvement.

Brain MRI was performed using a 0.25Tesla permanent magnet (ESAOTE VET-MR GRANDE, Esaote, Genoa, Italy) with the fox under general anesthesia. MRI sequences used included a Fast SE T2-W acquired in sagittal and transverse plane, a fluid attenuated inversion recovery (FLAIR) image, and a SE T1-W acquired in transverse plane before and after intravenous administration of paramagnetic contrast medium (MagneGita, gadopentetate dimeglumine 500mmol/mL, insight agents; 0.15mmol/kg BW). T2W and FLAIR images showed a sharply hyperintense, well demarcated lesion at the ventromedial surface of the right temporal lobe with focal involvement of the ventrolateral portion of mesencephalic tegmentum and adjacent caudo-ventrolateral portion of the right thalamus (Figs. 2, 3). In the temporal lobe signal changes involved both gray and white matter with major involvement of cerebral cortex of the parahippocampal gyrus and ventral portion of right hippocampus. The lesion appeared isointense on T1-W images with mild and irregular enhancement after contrast medium administration (Fig. 2). No mass effect was evident. The distribution of the lesion matched the territory of the right caudal cerebral artery and its paramedian branches with possible involvement of caudal perforating arteries arising from basilar bifurcation. These findings were primarily suggestive of vascular ischemic lesion while inflammatory conditions were considered less likely. Protein levels (14 mg/dl; reference interval: < 30 mg/dl) and cell count (3 cell/ μ l; reference interval: 0-3 cell/ μ l) of a CSF sample collected from the cerebellomedullary cistern were apparently normal. Fecal flotation test was positive for ascarids eggs and two consecutive Baermann tests were negative for strongyles and *Crenosoma vulpis* larvae.

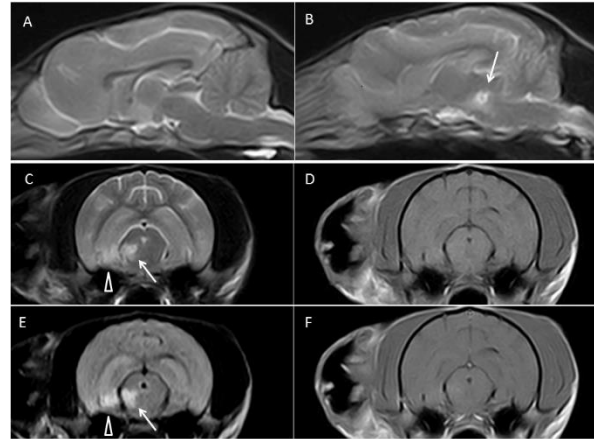

Fig. 2. First MRI of the brain. (A): midsagittal and (B): right parasagittal T2-weighted MRI images. (C): Transverse T2-weighted, (D): T1-weighted, (E): FLAIR and (F): contrast-enhanced T1-weighted MRI images obtained at the level of the rostral midbrain. T2W ad FLAIR images show a sharply hyperintense well demarcated lesion affecting the ventrolateral portion of mesencephalic tegmentum (arrows) and adjacent caudo-ventro-lateral portion of the right thalamus (not shown). The lesion extends to the medial surface of the right temporal lobe with involvement of cerebral cortex of the parahippocampal gyrus and ventral portion of right hippocampus (arrowheads).The lesion appears isointense on T1-W images with faint and irregular enhancement after contrast medium administration. No mass effect is evident.

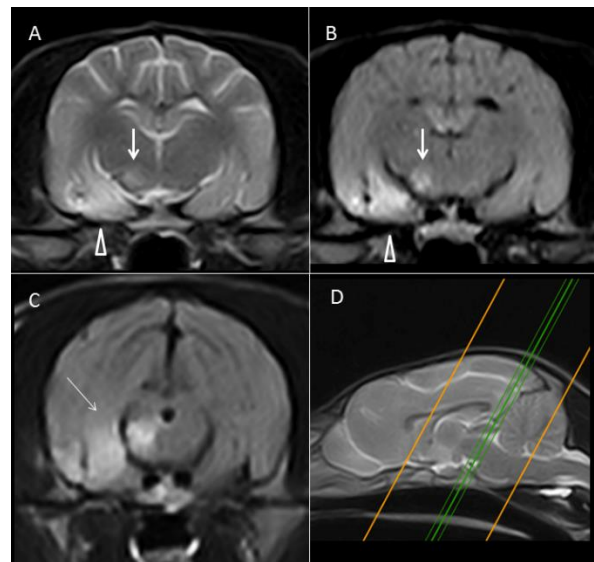

Fig. 3. First MRI of the brain. (A): Transverse T2-weighted and (B): FLAIR MRI images obtained at the level of the caudal thalamus. The mesencephalic lesion extended cranially with focal involvement of the caudo-ventro-lateral portion of the right thalamus (arrows). In the temporal lobe signal changes involved both gray and white matter of the parahippocampal gyrus. (C): Oblique-transverse FLAIR image at level of cross reference in image (D), showing in detail the mesencephalic and telencephalic lesion extension (thin arrow).

Table 1. Hemato-biochemical findings.

Analyte	Value	Reference intervals for juvenile <i>Urocyon Littoralis</i> (§)	Mean values for <i>Vulpes velox</i> (¶)	Reference intervals for adult dogs (*)
RBC (x10 ⁶ /µl)	14.94	5.9-8.4	9.46 ± 0.92	5.7-8.56
Hb (g/dl)	17.6	11.4-16.2	17.95 ± 1.84	14.1-21.2
HCT (%)	61.9	37.4-54.2	51.15 ± 4.84	39.0-59.2
MCV (fl)	41.4	57-71	53.65 ± 2.33	63.1-72.6
MCH (pg)	11.8	17.6-20.7	18.57 ± 0.61	21.8-25.4
MCHC (g/dl)	28.4	27.7-34.5	34.47 ± 1.19	33.3-36.8
NRBC (/100 WBC)	0	0-6	n.a.	0-0
WBC (x10 ³ /µl)	5.92	6.7-15.7	5.05 ± 1.354	5.45-12.98
Absolute segmented neutrophils (/µl)	2424	3567-10836	n.a.	3555-9314
Absolute band neutrophils (/µl)	0	0-110	n.a.	0-286
Absolute lymphocytes (/µl)	1858	666-5217	n.a.	1169-3810
Absolute monocytes (/µl)	550	66-1026	n.a.	186-798
Absolute eosinophils (/µl)	1047	87-2882	n.a.	104-1164
Absolute basophils (/µl)	41	0-429	n.a.	0-106
PLT (x10 ³ /µl)	418	-	n.a.	176-479
ALP (U/l)	81	13-184	53.43 ± 76.25	24-40
ALT (U/l)	304	45-305	n.a.	30-60
AST (U/l)	52	27-154	n.a.	19-29
CK (U/l)	142	94-3045	n.a.	49-126
TP (g/dl)	6.5	4.9-7.6	6.28 ± 0.63	5.9-71
Albumin (g/dl)	2.6	2.6-3.8	2.83 ± 0.26	3.0-3.4
Globulin (g/dl)	3.9	2.2-4.4	3.45 ± 0.68	2.6-3.4
Total bilirubin (mg/dl)	0.2	0.0-0.2	0.17 ± 0.16	0.13-0.2
BUN (mg/dl)	35	10-36	23.35 ± 6.77	21-48
Creatinine (mg/dl)	0.82	0.4-1.0	0.79 ± 0.63	0.76-1.09
Cholesterol (mg/dl)	200	107-197	n.a.	175-248
Glucose (mg/dl)	120	91-199	100.87 ± 48.61	100-109
Calcium (mg/dl)	10.2	8.0-10.3	11.57 ± 1.78	9.5-10.7
Phosphorus (mg/dl)	6.2	3.3-8.8	5.69 ± 1.26	2.1-3.8
Bicarbonate (mEq/l)	22.9	10-21	n.a.	17.4-24.2
Chloride (mEq/l)	113	105-118	n.a.	110-115
Potassium (mEq/l)	5.0	3.7-5.5	5.0 ± 0.66	4.2-4.5
Sodium (mEq/l)	147	141-154	148.78 ± 4.64	145-148

(WBC): white blood cell; (RBC): red blood cell; (Hb): hemoglobin; (HCT): hematocrit; (MCV): mean corpuscular volume; (MCH): mean corpuscular hemoglobin; (MCHC): mean corpuscular hemoglobin concentration; (NRBC): nucleated red blood cell; (PLT): platelets; (ALP): alkaline phosphatase; (ALT): alanine transaminase; (AST): aspartate transaminase; (CK): creatine kinase; (TP): total protein; (BUN): blood urea nitrogen; (n.a.): not available.

(§) Biochemical and hematologic reference intervals for the island fox (*Urocyon littoralis*) (Inoue *et al.*, 2012).

(¶) Mean values for haematology and serum biochemistry from a population of swift foxes (*Vulpes velox*) (Mainka, 1988).

(*) Reference values provided by a certified veterinary laboratory (San Marco Veterinary Laboratory, Padova, Italy)

Complete blood (cell) count (CBC), and biochemical profile were also carried out. Hemato-biochemical analysis apparently revealed erythrocytosis, microcytosis, hypochromic red blood cells and mild neutropenia (Table 1 - hemato-biochemical results were compared with the reference values of the island fox and dogs, and with mean values available for *Vulpes velox*).

Within 30 days of hospitalization the fox showed progressive clinical improvement without medical therapy. A second neurological examination revealed normalization of vestibular signs and left side postural reactions with residual mild left circling.

A MRI of the brain was repeated using the same sequence protocol. The second imaging examination showed significant reduction in size of the primary lesions and fluid replacement of T2 and FLAIR hyperintense mesencephalic areas previously detected (Fig. 4).

Based on MRI pattern of distribution and evolution of the lesions, spontaneous improvement of neurological signs and CSF analysis, a presumptive diagnosis of ischemic infarct in the territory of right caudal cerebral artery and its collateral branches was made. Involvement of right caudal perforating arteries arising from basilar bifurcation was also considered.

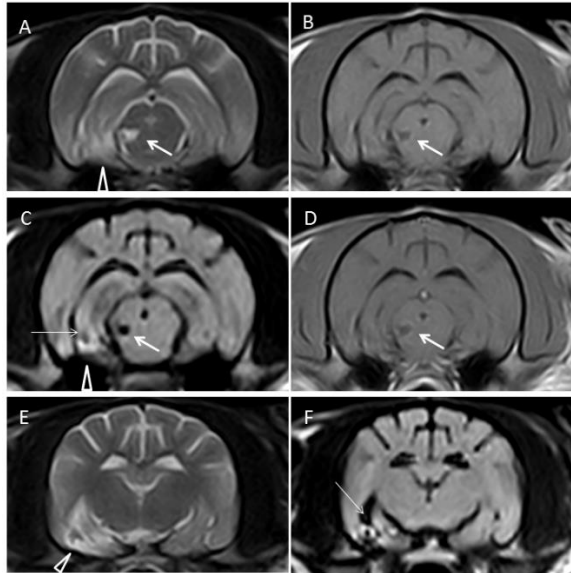

Fig. 4. Repeat MRI of the brain acquired 30 days after the first examination. (A): Transverse T2-weighted, (B): T1-weighted, (C): FLAIR and (D): contrast-enhanced T1-weighted MRI images obtained at the level of the rostral midbrain. There is significant reduction in size of the primary lesions and fluid replacement of T2 and FLAIR hyperintense mesencephalic areas previously detected (arrows). (E): Transverse T2-weighted and (F): FLAIR MRI images obtained at the level of the caudal thalamus showing normal parenchymal signal intensity of the thalamic area previously involved by the lesion. Slight residual hyperintensity is observed at the level of parahippocampal gyrus (arrowheads) with fluid signal at the level of the ventral portion of right hippocampus (thin arrows).

Discussion

Canidae is one of the most studied mammalian groups. From comparative studies on their neuroanatomy it has been clarified that the external cerebrum morphology of the modern Canidae is extremely uniform and, except for small differences in the shape and size of frontal gyri (sigmoid and proreal gyrus), characterized by lack of important differences between the genera (Radinsky, 1969, 1973, 1978; Lyras and Van Der Geer, 2003). Such uniformity can also be observed from the comparison of cross-sectional anatomy of the red fox and dog brain as revealed by previous MRI studies in both species (Kassab and Bahgat, 2007; Leigh *et al.*, 2008).

As reported in dogs (Garosi *et al.*, 2006), the imaging findings (shape and distribution of the lesions, absence of mass effect, signal intensity and evolution of the lesions) in the fox herein examined were suggestive of ischemic infarct in the territory of the right caudal cerebral artery (CCA).

In dogs, the CCAs arise from the caudal communicant arteries of the cerebral arterial circle (circle of Willis) and run caudo-laterally supplying blood to the caudal and medial surface of each telencephalic hemisphere.

Along their course the CCAs give rise to small branches to the ventro-medial portion of temporal lobes, to the caudo-lateral part of the thalamus and to the lateral mesencephalon (perforating arteries) (Barone, 2003; Garosi *et al.*, 2006; Hillock *et al.*, 2006).

The same territorial distribution of the CCAs have been proven in detailed anatomical studies on the vascular brain anatomy in the red fox and pampas fox (*Pseudalopex gymnocercus*).

In particular, specific collateral CCA branches to the piriform lobe, parahippocampal gyrus, thalamus and mesencephalon have been described in such species (Depedrini and Campos, 2003, 2007; Ozudogru *et al.*, 2012).

The distribution of the lesions observed on MRI in the ventrolateral mesencephalon, ventrolateral caudal thalamus, piriform lobe and para-hippocampal gyrus confirmed the course of the collateral CCA branches as also described in foxes (Depedrini and Campos, 2003, 2007; Ozudogru *et al.*, 2012) and matched the most commonly affected regions reported in dogs with CCA infarction (Garosi *et al.*, 2006).

However, for thalamic and midbrain lesions, concomitant involvement of caudal perforating arteries arising from basilar bifurcation could not be ruled out (Garosi *et al.*, 2006).

In this fox, the presence of vestibular signs resulted apparently unsolved and speculative.

In cats, unilateral experimentally-induced mesencephalic lesions, resulted in lateral tilt of the head toward the opposite side, while bilateral lesions induced dorsiflexion of the head (Fukushima *et al.*, 1987). Anatomical basis associated with these abnormal head posture involve dysfunction of the interstitial nucleus of Cajal (INC) (in the rostral midbrain adjacent to the periaqueductal gray matter), interstitiospinal fibres (that run in the medial longitudinal fasciculus) (Nyberg-Hansen, 1966) and their control on the rostral cervical muscles (Fukushima *et al.*, 1987).

In particular, unilateral induced lesion in INC or in its descending fibres up to the caudal region of mesencephalon, cause an increase in activity of the major ipsilateral dorsal neck muscles and in the contralateral obliquus capitis caudalis resulting in contralateral head tilt (Fukushima *et al.*, 1985, 1987; Kavaklis *et al.*, 1992).

Bilateral lesions induce activation of dorsal neck muscles producing dorsiflexion of the head (Fukushima *et al.*, 1987; Fukushima-Kudo *et al.*, 1987).

In dogs, mesencephalic dysfunction has been related with different abnormal neck and head posture (Garosi *et al.*, 2006; Goncalves *et al.*, 2011, Canal *et al.*, 2015). In dogs with ventrolateral thalamic infarctions, the lesions were associated with mesencephalic involvement resulting in contralateral or ipsilateral

head tilt as prevailing vestibular sign (Goncalves *et al.*, 2011).

Moreover, in two dogs with intracranial expansive lesions exerting bilateral compression of dorsal mesencephalon, permanent neck extension (retrocollis) has been observed and attributed to bilateral INC dysfunction (Canal *et al.*, 2015). Interestingly, neurological signs detected in this fox perfectly reflected those reported for ventrolateral thalamic infarctions with mesencephalic involvement in dogs (Garosi *et al.*, 2006; Goncalves *et al.*, 2011).

In this fox, as well as in previously reported canine cases, while compulsive circling and contralateral proprioceptive deficit were well explained by prosencephalic lesions, the neuroanatomic explanation of the concomitant ipsilateral vestibular signs is consistent with unilateral involvement of nucleus of Cajal in the rostral mesencephalon.

Thalamic dysfunction is also suspected to cause vestibular signs in dogs, especially after acute lesions (de Lahunta and Glass, 2009). The pathways for conscious balance perception involving a relay from a thalamic nucleus seems implicated in the vestibular thalamic syndrome (Brandt and Dieterich, 1999).

In attempt to identify possible underlying risk factors for brain infarction, hemato-biochemical analysis were performed. Unfortunately, normal reference values for red foxes (*Vulpes vulpes*) are not available in veterinary medical literature.

To the author's knowledge hemato-biochemical reference intervals for wild foxes are available only for the island fox (*Urocyon littoralis*) (Inoue *et al.*, 2012). In addition hematologic and serum chemistry mean values are available for the species *Vulpes velox* (Mainka, 1988). From the analysis of hemato-biochemical abnormalities detected in our fox using the reference values of the island fox and dogs, and by the comparison with mean values available for *Vulpes velox* species, erythrocytosis associated with microcytosis and hypochromic red blood cells and mild neutropenia were apparently detectable (Table 1). However, taking into account the possible variability existing among these different species, such abnormal findings were considered of doubtful interpretation.

Thus, in this fox the possible cause of brain infarction remains unclear due to the lack of further diagnostic evaluations (blood pressure measurement, thoracic and abdominal imaging evaluation, urinalysis, endocrine tests) and the equivocal relevance of hematobiochemical abnormalities.

Finally, this case is the first report of a presumptive thalamic and midbrain infarction in a fox showing multifocal encephalic syndrome with predominant vestibular dysfunction. This case suggests not only an anatomic but also a neurophysiologic analogy between dogs, cats and foxes.

Acknowledgments

The authors wish to thank all the staff of the Pingry Veterinary Hospital of Bari, Italy for their assistance with data collection.

Conflict of interest

The authors declare that there is no conflict of interests.

References

- Barone, R. 2003. Anatomia comparata dei mammiferi domestici: Neurologia, Vol. 6, 3rd ed. Edagricole, Bologna.
- Brandt, T. and Dieterich, M. 1999. The vestibular cortex: its locations, functions, and disorders. *Ann. N. Y. Acad. Sci.* 871, 293-312.
- Canal, S., Baroni, M., Falzone, C., De Benedictis, G.M. and Bernardini, M. 2015. Dorsal midbrain syndrome associated with persistent neck extension: clinical and diagnostic imaging findings in two dogs. *Can. Vet. J.* 56, 1261-1265.
- de Lahunta, A. and Glass, E. 2009. *Veterinary Neuroanatomy and Clinical Neurology*. 3rd ed. Elsevier, St. Louis, Miss, USA, pp: 324.
- Depedrini, J.S. and Campos, R. 2003. A systematic study of the brain base arteries in the pampas fox (*Dusicyon gymnocercus*). *Braz. J. Morphol. Sci.* 20, 181-188.
- Depedrini, J.S. and Campos, R. 2007. Systematization, distribution and territory of the caudal cerebral artery on the surface of the brain in pampas foxes (*Pseudalopex gymnocercus*). *Braz. J. Morphol. Sci.* 24, 126-136.
- Dewey, C.W. 2003. Vascular encephalopathies in the dog and cat. *Proc. 21st ACVIM Forum*, pp: 398-400.
- Fukushima, K., Fukushima, J. and Terashima, T. 1987. The pathways responsible for the characteristic head posture produced by lesions of the interstitial nucleus of Cajal in the cat. *Exp. Brain Res.* 68, 88-102.
- Fukushima, K., Takahashi, K., Kudo, J. and Kato, M. 1985. Interstitial vestibular interaction in the control of head posture. *Exp. Brain Res.* 57, 264-270.
- Fukushima-Kudo, J., Fukushima, K. and Tashiro, K. 1987. Rigidity and dorsiflexion of the neck in progressive supranuclear palsy and the interstitial nucleus of Cajal. *J. Neurol. Neurosurg. Psych.* 50, 1197-1203.
- Garosi, L., McConnell, J.F., Platt, S.R., Barone, G., Baron, J.C., de Lahunta, A. and Schatzberg, S.J. 2006. Clinical and topographic magnetic resonance characteristics of suspected brain infarction in 40 dogs. *J. Vet. Intern. Med.* 20, 311-321.
- Garosi, L.S. 2010. Cerebrovascular disease in dogs and cats. *Vet. Clin. North Am. Small Anim. Pract.* 40, 65-79.
- Giannuzzi, A.P., DeSimone, A., Ricciardi, M. and Gernone, F. 2014. Presumptive Ischemic Brain

- Infarction in a Dog with Evans' Syndrome. Case Reports in Veterinary Medicine. Volume 2014, Article ID 456524.
- Goncalves, R., Carrera, I., Garosi, L., Smith, P.M., Fraser McConnell, J. and Penderis, J. 2011. Clinical and topographic magnetic resonance imaging characteristics of suspected thalamic infarcts in 16 dogs. *Vet. J.* 188, 39-43.
- Higgins, M.A., Rossmesl, J.H. Jr. and Panciera, D.L. 2006. Hypothyroid-associated central vestibular disease in 10 dogs: 1999-2005. *J. Vet. Intern. Med.* 20, 1363-1369.
- Hillock, S.M., Dewey, C.W., Stefanacci, J.D. and Fondacaro, J.V. 2006. Vascular encephalopathies in dogs: incidence, risk factors, pathophysiology, and clinical signs. *Compend. Contin. Educ. Pract. Vet.* 28, 196-207.
- Inoue, H., Clifford, D.L., Vickers, T.W., Coonan, T.J., Garcelon, D.K. and Borjesson, D.L. 2012. Biochemical and hematologic reference intervals for the endangered island fox (*Urocyon littoralis*). *J. Wildl. Dis.* 48, 583-592.
- Kassab, A. and Bahgat, H. 2007. Magnetic Resonance Imaging and cross-sectional anatomy of the brain of the red fox (*Vulpes vulpes*). *Vet. Med. J. Giza.* 55, 779-786.
- Kavaklis, O., Shima, F., Kato, M. and Fukui, M. 1992. Ipsilateral pallidal control of the sternocleidomastoid muscle of cats: Relationship to the side of thalamotomy for torticollis. *Neurosurgery* 30, 724-730.
- Leigh, E.J., Mackillop, E., Robertson, I.D. and Hudson, L.C. 2008. Clinical anatomy of the canine brain using magnetic resonance imaging. *Vet. Radiol. Ultrasound.* 49, 113-121.
- Lyras, G.A. and Van Der Geer, A.A.E. 2003. External brain anatomy in relation to phylogeny of Caninae (Carnivora: Canidae). *Zool. J. Linn. Soc.* 138, 505-522.
- Mainka, S.A. 1988. Hematology and serum biochemistry of captive swift foxes (*Vulpes velox*). *J. Wildl. Dis.* 24, 71-74.
- Nyberg-Hansen, R. 1966. Sites of termination of interstitiospinal fibers in the cat. An experimental study with silver impregnation methods. *Arch. Ital. Biol.* 104, 98-111.
- Ozudogru, Z., Can, M. and Balkaya, H. 2012. Macro-Anatomical Investigation of the Cerebral Arterial Circle (Circle of Willis) in Red Fox (*Vulpes vulpes* Leunnoeus, 1758). *J. Anim. Vet. Adv.* 11, 2861-2864.
- Radinsky, L.B. 1969. Outlines of canid and felid brain evolution. *Ann. N. Y. Acad. Sci.* 167, 277-288.
- Radinsky, L.B. 1973. Evolution of the canid brain. *Brain Behav. Evol.* 7, 169-202.
- Radinsky, L.B. 1978. The evolutionary history of dog brains. *Museologia* 10, 25-29.
- Wessmann, A., Chandler, K. and Garosi, L. 2009. Ischaemic and haemorrhagic stroke in the dog. *Vet. J.* 180, 290-303.